Parasitosis in Appendectomy Cases

Ülkü Karaman¹, Emine Türkmen², Meryem Iraz³, Turgay Karataş⁴, Cemil Çolak⁵

¹Ordu University, School of Health, Ordu, Turkey

²Department of Pathology, İnonu University, Medical Faculty, Malatya, Turkey.

³Department of Microbiology, Malatya State Hospital, Malatya, Turkey.

⁴Department of General Surgery, Malatya State Hospital, Malatya, Turkey.

⁵Department of Statistics, Fırat University, Elazığ, Turkey.

Eur J Gen Med 2010;7(3):317-320

Received: 22.04.2009 Accepted: 08.08.2009

This study partly presented in XVI. National Congress of Parasitology, 2005, Izmir, Turkey.

ABSTRACT

Aim: Obstruction of lumen of appendix vermiformis causes inflammation and requires surgery. The study aimed to detect any parasitosis in appendiceal specimens brought to pathology laboratory.

Method: A total 916 appendectomy specimens from Faculty of Medicine at Inonu University between 2002 and 2005 were examined for inflammation and luminal parasitosis.

Result: Adult worms and eggs of Enterobius vermicularis were detected in 23 (2.5%) of all cases, while Taenia spp. were found in only 2 (0.2%) cases. Also parasites were found in 8 of (2.0%) of 391 construction appendicitis, and in 5 (1.3%) of 384 acute appendicitis cases. Moreover, plasma cells and polymorphonuclear leukocytes were observed, respectively, in 18, and 2 of Appendix vermiformis cases with parasite. Eosinophils in lamina propria were detected in all cases.

Conclusion: Therefore, the intestinal parasitosis should be considered in the differential diagnoses of appendicitis. Education on how to prevent parasitosis should be included in training programs to avoid any unnecessary surgery.

Key words: Appendectomy specimen, inflammation, intestinal parasite, surgery.

Correspondence: Ülkü Karaman, PhD Ordu University, School of Health,

52100,Ordu, Turkey Tel: 90 530 426 22 44

E-mail: ulkukaraman@yahoo.com

Apendektomi Olgularında Parazitoz

Amaç: Appendiks vermiformisin lümeninin tıkanması inflamasyona neden olur ve operasyon gerektirir. Bu çalışmada patoloji laboratuarına götürülen appendiks örneğinde parazitoz varlığının tespiti amaclandı.

Metod: : İnönü Üniversitesi Tıp Fakültesinde 2002-2005 yılları arasında toplam 916 apendektomi örneği inflamasyon ve luminal parazitoz yönünden incelendi.

Bulgular: Enterobius vermikularisin erişkin kurt ve yumurtaları toplam vakaların 23 (%2,5)'inde tespit edilirken, tenya türleri sadece vakaların 2 (%0,2)'sinde bulundu. Ayrıca 391 konstrüksiyon apandisitin 8 (%2,0)'inde ve 384 akut apandisitin 5 (%1,3)'inde parazit bulundu. Ayrı zamanda sırasıyla 18 ve 2 parazitli appendiks vermiformis vakasında plazma hücreleri ve polimorfonükleer lökositler izlendi. Lamina propriada eozinofiller tüm vakalarda tespit edildi.

Sonuç: Bu nedenle intestinal parazitler apandisitin ayırıcı tanısında değerlendirilmelidir. Gereksiz cerrahileri önlemek için parazitozların nasıl engelleneceğine dair eğitim programları içersine yerleştirilmelidir.

Anahtar kelimeler: Apendektomi örneği, inflamasyon, intestinal parazit, cerrahi

INTRODUCTION

The prevalence of intestinal cases is closely related with socio-economic conditions, eating and hygienic habits, climate, environmental conditions, infrastructure, and literacy. Turkey is among the countries where parasite contamination is most prevalent (1-3). Cyst and trofozoid forms of protozoon parasites in intestines, and adults, larvae and eggs of helminthes can settle in appendix vermiformis (4-7). Lumen obstruction of appendix vermiformis can also cause inflammation and requires immediate surgery (2). This study aimed in appendix vermiformis brought to pathology laboratory to detect, whether was parasites in the patients that underwent operation due to the diagnosis of appendicitis.

MATERIALS AND METHODS

Materials

A total 916 appendiceal specimens examined in Pathology Department in Faculty of Medicine at Inonu University between 2002 and 2005 were reevaluated in terms of inflammation and luminal parazitosis. The current study comprised 508 male and 408 female patients living in Malatya, aged between 0 and 61.

Histological Diagnosis

Tissue specimens brought to pathology laboratory were examined after hematoxylen-eosin (HE) staining.

Statistical Analysis

Values were given as numbers and percentages. The results were assessed by using chi-square test for independent samples. p<0.05 was considered statistically significant. Statistical analysis was performed using SPSS 10.0 for Windows.

RESULTS

Parasites were found in 25 (2.7%) out of 916 examined appendectomy specimens. Adult worms (Figure 1) of Enterobius vermicularis were detected in 23 (2.5%) of all cases, and Taenia spp. eggs (Figure 2) were found in 2 (0.2%) cases. Plasma cells and polymorphonuclear leukocytes were observed in 18 and 2, respectively, of parasite-detected appendix vermiformis cases, while eosinophils in lamina propria were detected in all cases. No significant difference was detected between the incidence rates in terms of gender (Chi-square=0.022, p>0.05) (Table 1). Similarly, any significant difference was not observed between the incidence rates in terms of age (Chi-square=2.38, p>0.05) (Table 2).

DISCUSSION

In the present study a total of 916 appendectomy specimens were examined. Parasites were found in lumen in 25 (2.7%) of the cases. Adult worms and eggs of E. vermicularis, and Taenia spp. were found in 2.5% and 2%, respectively, of all cases. Comparison of both the rates of parasitism and gender, and the rate of parasitism and age revealed no significance. Moreover, of the cases in whose appendix vermiformis parasite was detected, 18 had plasmocytes, and 2 had polymorphonuclear leucocytes, while eosinophils in lamina propria were detected in all.

The rate of parasitosis in appendectomy specimens varied between 0.46% and 40% in similar studies reported in the literature (8-12). On contrary to these reports, Pamir et al. (13) denied any parasitism in their 71 appendectomy specimens. Moreover, Pannchalingam et al. (14) reported to have found an E. vermicularis during

Table 1. Distribution of parasite percentage according to gender

Gender	Positive	Negative	Total
	n(%)	n(%)	n
Male	13(2.6)	495(97.4)	508
Female	12(2.9)	396(97.1)	408
Total	25(2.7)	891(97.3)	916

Table 2. Distribution of parasite percentage according to age groups

Age Groups	Positive	Negative	Total
	n(%)	n(%)	n
0-20	4(1.5)	261(98.5)	65
21-40	11(3.5)	301(96.5)	12
41-60	5(2.7)	180(97.3)	85
>61	5(3.2)	149(96.8)	54
Total	25(2.7)	891(97.3)	16

laparoscopic appendectomy. Beredesen et al. (15) found E. vermicularis in 12.5% of the appendices removed from children. Various results obtained from former studies are probably due to the characteristics of the regions, including socio-economical conditions, eating habits, type of parasite, living standards and the sample of the study.

Taking into account the findings of our present study, we concluded that the cases with lymphatic hyperplasia cause unnecessary surgery, resembling acute appendicitis symptoms and findings. Therefore, intestinal parasitosis should be considered in differential diagnosis of appendicitis. Nutting et al. (16) described an unusual case of an 11-year-old girl who had right lower quadrant pain due to unilateral salpingitis, suppurative omentitis and periappendicitis, and the etiologic agent was the parasite E. vermicularis in that case. Sah and Bhadani (17) reported E. vermicularis was found more frequently (8.45%) in uninflammated and histologically normal appendices when compared with those with inflammation and histopathologic findings of acute appendicitis (0.56%).

In conclusion, prevention of parasitosis employing training programs is suggested to decrease the number of unnecessary appendectomy operations.

Acknowledgement

We thank to Prof. Nilgun Daldal, Prof. Engin N. Aydin, and Asist. Prof. Metin Atambay for the contributions of this study.

REFERENCES

- Sümer Z, Koçoğlu G, Sümer H, Ozçelik S. Intestinal parasites and physical development interaction. Acta Parasitol Turcica 2000;22:391-3.
- Unat EK, Yucel A, Atlas K, Samasti M. Unat's Medical Pathology. Eukaryote parasites in human and related diseases. Istanbul. (5th issue). J Cerrahpasa univ Fac Med 1995;15:381-7.
- Yilmaz M, Ay S, Orak S, Ascı Z, Yucel AY. Prevalence of intestinal parasites among cleaning workers in municipality of Elazığ province and workers in Meat and Fish Institution. Acta Parasitol Turcica 1989; 13:59-62.
- Canda MS, Canda TC. Sparse settlement in unilocular cystic echinococcosis (13 cases). T J Ecopathol 1995; 1:121-124.

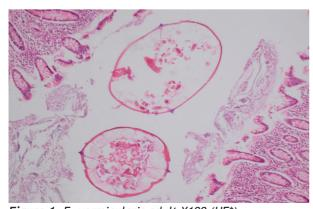

Figure 1. E. vermicularis adult X100 (HE*) *HE: Hematoxylen-eosin staining.

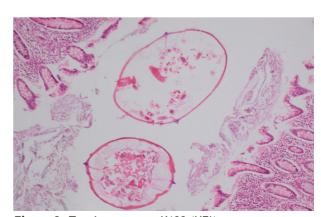

Figure 2. Taenia spp. eggs X100 (HE*)

- Canda T, Saygi G. Parasited appendicitis in Erzurum region. Acta Parasitol Turcica 1978; 1: 85-97.
- Dulger M, Saygi G. Pathologic symptoms found in appendicitis. Acta Parasitol Turcica 1984; 17:83-87.
- 7. Neafie RC, Connor DH, Meyers WM. Enterobiasis pathohology of tropical and extraordinary diseases. Volume two (Ed. Binford CH, Connor DH.). Washington: 1976;455-60.
- Agarwala N, Liu CY. Laparoscopic appendectomy. J Am Assoc Gynecol Laparosc 2003;10:166-8.
- 9. Bozkurt B, Dener C, Başak K. The infestation of appendix Enterobius vermicularis. T J Ganstorenterol 1994;5:285-8.
- Egilmez R, Saygi G, Aker H, Elagöz S. Retrospective analysis of appendix vermiformis specimens for intestinal helminths. T J Ecopathol 2000;6:1-4
- Kabukcuoglu S, Dogan N, Bildirici K, Tel N. The incidence and distribution of parasited appendicitis cases in Eskişehir. Acta Parasitol Turcica 2000;24:255-8.

- 12. Isik B, Yilmaz M, Karadag N, Kahraman L, Sogutlu G, Yilmaz S, Kirimlioglu V. Appendiceal Enterobius vermicularis infestation in adults. Int Surg 2007;92(4):221-5.
- 13. Pamir I, Diyarbakir S, Aydin NE, Kuyucu Y. Appendix Vermiformis: an analysis of its morphology and acute inflammation. J Ankara Univ Fac Med 1990;22:675-82.
- Panchalingam L, Driver C, Mahomed AA. Elective laparoscopic appendicectomy for chronic right iliac fossa pain in children. J Laparo&Avdan Surg Tec 2005;15:186-9.
- Bredesen J, Falensteen Lauritzen A, Kristiansen VB, Sorensen C, Kjersgaard P. Appendicitis and enterobiasis in children. Acta Chir Scand 1988;154:585-7.
- 16. Nutting SA, Murphy F, Inglis FG. Abdominal pain due to Enterobius vermicularis. Can J Surg 1980;23:286-7.
- 17. Sah SP, Bhadani PP. Enterobius vermicularis causing symptoms of appendicitis in Nepal Trop Doct 2006;36:160-2.