https://www.ejgm.co.uk/

OPEN ACCESS

Confluent cavitated nodules in invasive mucinous adenocarcinoma: A case report

Madaleine López-Hinostroza 1 💿, Juan Dávila 2 💿, Angélica Y. Asencio 2 💿, Jeel Moya-Salazar 3,4* 💿

¹Department of Respiratory Disease, Hospital Nacional Guillermo Almenara Irigoyen, Lima, PERU

²Department of Pathology, Hospital Nacional Guillermo Almenara, Lima, PERU

³South American Center for Research in Education and Public Health, Universidad Norbert Wiener, Lima, PERU

⁴ Department of Pathology, Hospital Nacional Docente Madre Niño San Bartolomé, Lima, PERU

*Corresponding Author: jeel.moya@uwiener.edu.pe

Citation: López-Hinostroza M, Dávila J, Asencio AY, Moya-Salazar J. Confluent cavitated nodules in invasive mucinous adenocarcinoma: A case report. Electron J Gen Med. 2023;20(4):em494. https://doi.org/10.29333/ejgm/13151

ARTICLE INFO	ABSTRACT
Received: 02 Jan. 2023	Invasive mucinous adenocarcinoma is a rare variant of lung adenocarcinoma. Here, we present the case of a
Accepted: 20 Jan. 2023	patient with invasive mucinous adenocarcinoma with cavitary lung lesions. A 61-year-old painter-and-bricklayer. She was admitted due to mMRC2 dyspnea, a dry cough that during hospitalization mobilizes dense, abundant secretions, and becomes demanding. Differential diagnoses were made based on clinical symptoms and images, performing multiple laboratory tests ruling out immunosuppression, and two video-bronchofibroscopies finding the diagnosis in the transbronchial lung biopsy: Invasive mucinous adenocarcinoma that would explain the abundant bronchorrhea, advanced stage and poor prognosis led to ventilatory failure and death of the patient.
	Keywords: lung cancer, lung cavity, invasive mucinous adenocarcinoma, prognosis, computed tomography, Peru

INTRODUCTION

Globally, there is an increase in cases of lung cancer, being the most important factor in cancer mortality [1]. Lung adenocarcinoma (ADC) is the most common subtype, accounting for approximately 40% of cases, and the invasive mucinous adenocarcinoma (IMA) variant has clinicopathological, radiological, and molecular features distinct from other ADCs [2, 3].

With an uncertain prognosis, IMA presents invasive patterns of columnar/goblet cells with abundant intracytoplasmic mucin [4, 5] and multiple consolidations or ground-glass opacities on computed tomography (CT) mimicking pneumonia. IAM with cavitary lesions has also been reported, although no cases of IMA with multiple lung cavities have been reported in Peru.

We report a case of IMA with confluent cavitary lesions in the lung following the guidelines of the CARE guide for case reports [6-9].

CASE REPORT

Case Presentation

An unseemliness, 61-year-old painter-and-bricklayer, with a history of recently diagnosed gonarthrosis, diabetes mellitus (treated with insulin R on a sliding scale), and smoker with IPY: 1.33, was referred to the emergency area of Hospital Nacional Guillermo Almenara (Peru) for not improving the previous management of mMRC2 dyspnea. Physical examination revealed clubbing of both hands, diffuse inspiratory and expiratory wheezing in bilateral lung fields, and bibasal crackles. General examination was unremarkable.

He has 25 years of work as a painter of electrical appliances with the use of personal protective equipment (PPE) and as a bricklayer without the use of PPE. One month ago, he had mMRC2 dyspnea, dry cough, and asthenia, and before admission, he went to a doctor for SatO2: 90% to FiO2: 21% and received treatment for infection with ceftriaxone and ciprofloxacin for seven days without clinical improvement. During his hospitalization, the cough was hyaline, and semidense, with hemoptoic features that became harsh, requiring supplemental low-flow oxygen using a 2L nasal cannula, Fio2: 28%, and maintaining Sato2: 97%.

Investigations

Antigen testing and PCR were performed for SARS-CoV-2 and were negative. He had multiple negative sputum smears, normal biometric parameters, viral hepatitis profile, HTLV-1/2, HIV, tumour markers, and rheumatology profile: negative. In addition, the CD4+/CD8+ count was normal, ruling out immunosuppression. The set of tests performed on the patient is shown in **Figure 1**.

Chest transmission electron microscopy (TEM) with contrast shows multiple dense nodules randomly distributed bilaterally, with a tendency to basal consolidation and cavitated (**Figure 2**).

Copyright © 2023 by Author/s and Licensed by Modestum. This is an open access article distributed under the Creative Commons Attribution License which permits unrestricted use, distribution, and reproduction in any medium, provided the original work is properly cited.

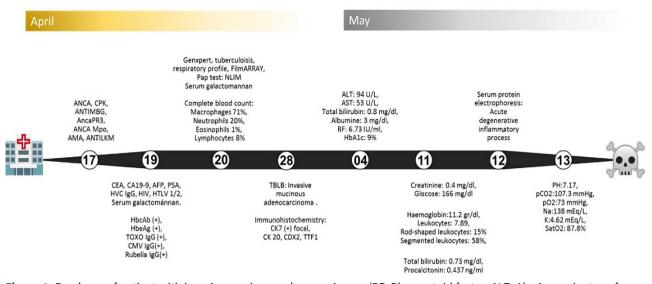

Figure 1. Roadmap of patient with invasive mucinous adenocarcinoma (RF: Rheumatoid factor; ALT: Alanine aminotransferase; AST: Aspartate aminotransferase; HbA1c: Hemoglobin A1c; TBLB: Transbronchial lung biopsy; HbcAb: Hepatitis B virus core antibody; HbeAg: Hepatitis B antigen; TOXO: Toxoplasma; CMV: Cytomegalovirus; ANCA: Antineutrophil cytoplasmic auto-antibodies; ANTILKM: Anti-liver kidney microsomal antibody type 1; AMA: Anti-mitochondrial autoantibodies; AncaPR3: Differentiate proteinase 3-ANCA; ANCA Mpo: Myeloperoxidase-ANCA; ANTIMBG: Anti-glomerular basement membrane disease; CPK: Creatine phosphokinase; CA19-9: Carbohydrate antigen 19-9; CEA: Serum carcinoembryonic antigen; AFP: Alpha fetoprotein; PSA: Prostate specific antigen; Pap-test: Papanicolaou-test, NLIM: Negative for intraepithelial lesion/malignancy; CK7: Cytokeratin 7; CK: Cytokeratin 20; CDX2: Homeobox protein CDX-2; TTF1: Thyroid transcription factor 1; & SatO2: Oxygen saturation) (Source: Own creation ©Jeel Moya-Salazar)

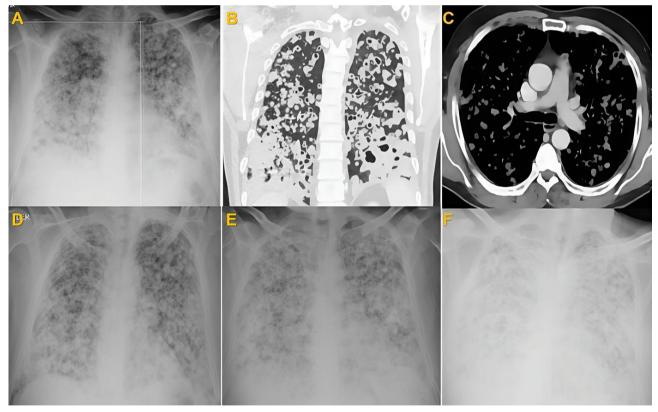

Figure 2. Follow-up of radiological alterations of patient with cavitated nodules & IMA: (A) Emergency admission (X-ray); (B & C). Hospitalization in pulmonology, day 2 TEM chest c/c; (D) Post first flexible bronchoscopy (X-ray); (E) Post second flexible bronchoscopy (X-ray); & (F) Day of death (Source: Own creation © Madaleine López-Hinostroza)

For this reason, acute pneumonic process and nicotic aetiology were considered. The first bronchoalveolar lavage (BAL) video bronchoscopy was performed in W5 of right lung with results of cell count (macrophages: 71%, neutrophils 20%, eosinophils 1%, lymphocytes 8%) PAP (papanicolaou test)

negative for neoplastic cells, culture, fungi film array, sputum smear test, galactomano, and genxpert respiratory panel: negative. The procedure was suspended due to acute respiratory failure (Sato2<80%), recovering with oxygen supplemental.

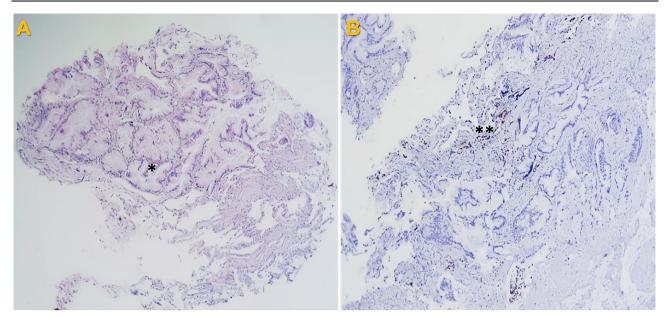

Figure 3. Histopathological results: (A) Lung biopsy by bronchoscopy in H&E (100X)–Invasive mucinous adenocarcinoma at the level of the lung parenchyma (*) & (B) TTF1 presence of nuclear staining at the level of the alveoli and negativity at the level of the neoplasm (**) (Source: Own creation © Angélica Y Asencio)

The day after the procedure, he presented an episode of fever, cough with dense yellow-greenish fetid expectoration, polypneic, and increased need for supplemental oxygen, starting treatment with piperacillin/tazobactam, classifying as hospital-acquired pneumonia (clinical pulmonary infection score scores two points), culminating treatment for 10 days. On the same day, the result of BAL and sputum culture was obtained: *Klebsiella pneumoniae spp ozaenae pansensitive*.

Seven days later, a second video bronchoscopy was performed, effecting transbronchial lung biopsy (TBLB) in LB10b of left lung, obtaining seven samples for histopathological study. The results of the TBLB diagnosed an IMA, with immunohistochemistry suggesting a primary pulmonary location with cytokeratin (CK) 7: focal positive, CK 20: negative, CDX2: negative, Thyroid transcription factor 1 (TTF1): negative (**Figure 3**).

Treatment

For NIH treatment, piperacillin/tazobactan 4.5 g every six hours for 10 days was used. In addition, codeine 20 mg every eight hours IV, enoxaparin 40 mg every 24 hours, SC acetylcysteine 200 mg every eight hours per os (P.O.) and salbutamol 2 puffs every four hours × were administered. The development of respiratory complications such as abundant bronchorrhea defined the additional use of tranexamic acid 1 g every eight hours IV, salmeterol/fluticasone 50 ug/250 ug 2 puffs every 12 hours × AEC, and after evaluation by oncology, morphine 30 mg diluted in Nacl 0.9% was used, and infused at 5 cc/h.

Outcome and Follow-Up

Seven days later, severe pulmonary compromise was evidenced, which progressed with respiratory deterioration, poor ventilatory pattern, inspiratory and expiratory wheezing in PCA, multiple shots, cough with increased mobilization of dense hyaline secretions, greater requirement for oxygen therapy with a Venturi mask at FiO2: 50% with SatO2: 97%, and arterial blood gas test results showed respiratory acidosis type II. The patient was evaluated by oncology, which suggested support and quality of life measures, for which analgesia was started with morphine infusion and inhalation therapy, presenting agonal breathing, with death the following day.

DISCUSSION

IMA was defined as a rare variant of ADC because it occurs in 5% to 10% of cases according to a consensus of three lung cancer and respiratory disease research organizations [10]. As a rare entity, its diagnosis is usually dismissed as part of the differential diagnosis of lung cavities; therefore, clinical case reports in Peru are uncommon, as these carcinomas accounted for only 3.8% of cases [11].

Although the clinical presentation may show non-cavitary alterations, cases with cavitary lesions tend to have a poor prognosis due to complications and the rapid deterioration of patients, as we reported in this case, coinciding with other previous reports [7, 12]. Upon patient admission, an infectious process associated with tuberculosis or pneumonia was considered due to the radiological characteristics, as has been reported in IMA with *mycobacterium fortuitum* infection [13]. It is important to consider IMA with cavitary radiologic features as part of the differential diagnosis.

The differential diagnosis of cavitated lung lesions is mainly of infectious aetiology and from the neoplastic point of view, squamous cell carcinoma is the most com-mon (part A in **Figure 3**). Additionally, the multicentric presentation gives a suspicion of a metastatic lesion rather than a primary one; however, this could be explained by the aerogenic dissemination of the mucinous adenocarcinoma that causes multilobar and bilateral lesions (part B in **Figure 3**). Microscopically, it is characterized by cells with abundant intracytoplasmic mucin and small basal nuclei. His immunohistochemical profile was positive for CK7 and CK20 and negative for TTF1 and napsin A.

CONCLUSION

We report one of the first cases in Peru of IMA's lung cavitated lesions with tissue positivity for CK7 and CK20. IMA is a rare variant of adenocarcinoma that does not always present with lung cavity lesions. Multiple cavity lesions in the lung can be caused by a variety of conditions, such as tuberculosis and primary lung cancer, therefore, IAM should be considered as part of the differential diagnosis. Invasive mucinous adenocarcinoma with cavitary lesions has a poor prognosis due to complications and rapid patient deterioration.

Author contributions: ML-H & JM-S: provided study concept & design, data acquisition, data management, & wrote manuscript; JD: provided study concept & design, data acquisition, & data management; & AYA: data acquisition, data management, & wrote manuscript. All authors have agreed with the results and conclusions.

Funding: No funding source is reported for this study.

Acknowledgements: The authors would like to thank the Nesh Hubbs team for their logistics support and the field research of this study.

Ethical statement: Authors stated that the results presented show the results found in the study in compliance with international guidelines for scientific research. All authors have considered the "Ethical Responsibilities" included in these standards.

Declaration of interest: No conflict of interest is declared by authors. **Data sharing statement:** Data supporting the findings and conclusions are available upon request from the corresponding author.

REFERENCES

- Sung H, Ferlay J, Siegel RL, et al. Global cancer statistics 2020: GLOBOCAN estimates of incidence and mortality worldwide for 36 cancers in 185 countries. CA Cancer J Clin. 2021;71(3):209-49. https://doi.org/10.3322/caac.21660 PMid:33538338
- Fan L, Fang MJ, Li ZB, et al. Radiomics signature: A biomarker for the preoperative discrimination of lung invasive adenocarcinoma manifesting as a ground-glass nodule. Eur Radiol. 2019;29(2):889-97. https://doi.org/10. 1007/s00330-018-5530-z PMid:29967956
- Geles A, Gruber-Moesenbacher U, Quehenberger F, et al. Pulmonary mucinous adenocarcinomas: Architectural patterns in correlation with genetic changes, prognosis and survival. Virchows Arch. 2015;467(6):675-86. https://doi.org /10.1007/s00428-015-1852-2 PMid:26450556
- Lee HY, Cha MJ, Lee KS, et al. Prognosis in resected invasive mucinous adenocarcinomas of the lung: Related factors and comparison with resected nonmucinous adenocarcinomas. J Thorac Oncol. 2016;11(7):1064-73. https://doi.org/10.1016/j.jtho.2016.03.011 PMid:27016260

- Shim HS, Mari-Kenudson, Zheng Z, et al. Unique genetic and survival characteristics of invasive mucinous adenocarcinoma of the lung. J Thorac Oncol. 2015;10(8):1156-62. https://doi.org/10.1097/JTO.0000000 00000579 PMid:26200269
- Verma R, Bhalla AS, Goyal A, Jain D, Loganathan N, Guleria R. Ominous lung cavity "tambourine sign". World J Clin Cases. 2017;5(4):1538. https://doi.org/10.12998/wjcc.v5.i4. 153 PMid:28470008 PMCid:PMC5395984
- Nakamura S, Sugimoto H, Negoro K, Tanaka R. Invasive mucinous adenocarcinoma of the lung presenting with multiple cavities. Cureus. 2021;13(3):e13795. https://doi.org/10.7759/cureus.13795
- Masuzawa K, Minematsu N, Sasaki M, et al. Invasive mucinous adenocarcinoma of the lung presenting as a large, thin-walled cyst: A case report and literature review. Mol Clin Oncol. 2017;6(3):433-7. https://doi.org/10.3892/ mco.2017.1143 PMid:28451428 PMCid:PMC5403370
- Gagnier JJ, Kienle G, Altman DG, et al. The CARE guidelines: Consensus-based clinical case reporting guideline development. J Clin Epidemiol. 2014;67(1):46-51. https://doi.org/10.1016/j.jclinepi.2013.08.003 PMid: 24035173
- Travis WD, Brambilla E, Noguchi M, et al. International association for the study of lung cancer/American Thoracic Society/European Respiratory Society international multidisciplinary classification of lung adenocarcinoma. J Thorac Oncol. 2011;6(2):244-85. https://doi.org/10.1097/ JTO.0b013e318206a221 PMid:21252716 PMCid: PMC4513953
- Barrionuevo, C. Tipos moleculares de carcinoma pulmonar en el Instituto Nacional de Enfermedades Neoplásicas en pacientes atendidos entre los años 2007 y 2013 [Molecular types of lung carcinoma at the National Institute of Neoplastic Diseases in patients seen between 2007 and 2013] [Doctoral thesis]. Lima: Universidad Nacional Mayor de San Marcos; 2020.
- Wang T, Yang Y, Liu X, et al. Primary invasive mucinous adenocarcinoma of the lung: Prognostic value of CT imaging features combined with clinical factors. Korean J Radiol. 2020;22(4):652-62. https://doi.org/10.3348/kjr. 2020.0454 PMid:33236544 PMCid:PMC8005341
- Morichika D, Miyahara N, Hotta K, et al. Invasive mucinous adenocarcinoma mimicking organizing pneumonia associated with mycobacterium fortuitum infection. Intern Med. 2014;53(24):2795-9. https://doi.org/10.2169/ internalmedicine.53.2783 PMid:25500441