# What is Important in The Diagnose of Orbital Varix?

Neşe Asal, Mahmut Duymuş, Hasan Yiğit, Ömer Yılmaz, Alper Bozkurt, Uğur Koşar

#### ABSTRACT

Orbital venous varices are large tubular venous channels which generally have direct connection with the systemic venous system. Orbital venous varices are rare entity (less than 1, 3% of all orbital tumors) of orbital tumors, which often located in the intraconal area of orbital apex In suspicion of orbital venous varices, performing prone position with Valsalva maneuver during MRI examination will be helpful to the radiologist to diagnose the orbital venous varices.

Key words: Orbital venous varix, magnetic resonance imaging, prone position

## Orbital Varis Tanısında Önemli Olan Nedir

#### ÖZET

Orbital venöz varisler sistemik venöz ağ ile bağlantılı geniş tübüler kanallardır. orbital apeksin intrakonal alanında yerleşmiş nadir görülen (tüm orbital tümörlerin %1,3'ünden daha az) lezyonlardır. Orbital venöz varis şüphesinde Valsalva manevrası yaparak pron pozisyonda MR görüntüleme tanı koymada yardımcıdır.

Anahtar kelimeler: Orbital ven varis, magnetik rezonans görüntüleme, yüzüstü pozisyon

## INTRODUCTION

Orbital venous varices (OVV) are large tubular venous channels which generally have direct connection with the systemic venous system (1-2). OVV is a rare entity (less than 1, 3% of all orbital tumors) of orbital tumors, which often located in the intraconal area of orbital apex (3).

## CASE

22-year-old women admitted to the eye outpatient clinic with the complaint of unilateral proptosis with Valsalva maneuver and lean forward position. MRI (with IV Gadolinium injection) performed to the patient to determine the cause of the proptosis. In MRI, intraconal located, ill-defined mass lesion detected which

Ankara Training and Research Hospital, Department of Radiology, Ankara, Turkey

was extending to the orbital apex from the retro orbital area. The lesion was hypo intense in T1WI and hyper intense in T2WI. Post Gad images showed well contrast enhancement of venous channels. The diagnosis of the lesion was OVV with the clinical evaluation.

#### DISCUSSION

OVV are classified as primary and secondary. Primary OVV can be idiopathic or congenital. Secondary OVV are acquired due to increased blood pressure because of intracranial arteriovenous malformations, caroticocavernous fistula or dural arteriovenous fistula (4,5).

OVV are in continuity with the systemic circulation so increasing in systemic venous pressure induces the inter-

Correspondence: Mahmut Duymuş, Ankara Training and Research Hospital, Cebeci 06590 Ankara, Turkey Telephone: +903125953785 Fax: +903123626400 E-mail: mahmutduymush@yahoo.com

Received: 25.08.2012, Accepted: 04.11.2012

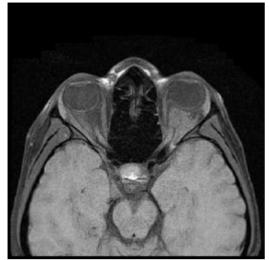

Figure 1. Axial T1-weighted MR image in prone position, white arrow indicates intraconal mass lesion

mittent proptosis (6). OVV may increase the intraocular preasure and increased preasure can cause optic nerve damage and vision impairment. Intralesional thrombosis, calcification or hemorrhage are the complications of the OVV (7). Without provocative examination (Valsalva maneuver) it is difficult or impossible to diagnose the OVV due to the completely collapse. Orbital venous pathologies are mimic each other. Contrast enhancement

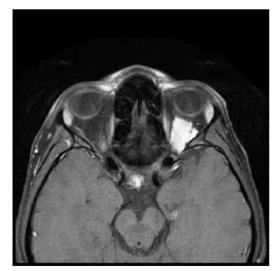

**Figure 2.** Axial T1-weighted MR image after IV Gad injection in prone position, white arrow indicates intensely enhancing intraconal mass lesion

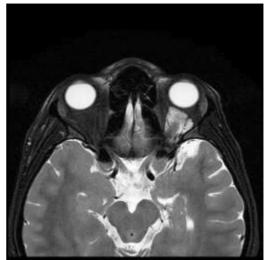

Figure 3. Axial T2-weighted MR image in prone position, revealing left sided intraconal mass lesion

in venous phase and enlargement with Valsalva maneuver can differ OVV from other venous situations (3). MRI images and the clinical findings should be evaluated together to diagnose the OVV.

In suspicion of OVV, performing prone position with Valsalva maneuver during MRI examination will be help-ful to the radiologist to diagnose the OVV.

## REFERENCES

- LeBedis CA, Sakai O. Nontraumatic orbital conditions: diagnosis with CT and MR imaging in the emergent setting. Radiographics 2008;28:1741-53
- 2. Ulus OS, Kararaslan E. Orbital varix: CT and MRI findings. European Journal of Radiology Extra 2010; 75:e51-3
- Karcıoğlu ZA. Diagnosis and Treatment in Vascular Tumors. In: Karcıoğlu ZA, ed. Orbital Tumors. New York: Springer Science+Business Media, 2005.
- Menon SV, Shome D, Mahesh L, et al. Thrombosed orbital varix - a correlation between imaging studies and histopathology. Orbit 2004;23:13-8
- Weill A, Cognard C, Castaings L, Robert G, Moret J. Embolization of an orbital varix after surgical exposure. AJNR 1998;19:921-3
- 6. Kandpal H, Vashisht S, Sharma R, Seith A. Imaging spectrum of pediatric orbital pathology: a pictorial review. Indian J Ophthalmol 2006;54:227-36
- Smoker WR, Gentry LR, Yee NK, Reede DL, Nerad JA. Vascular lesions of the orbit: more than meets the eye. Radiographics 2008;28:185-204