DOI: 10.15197/sabad.1.11.20

# Bellini Duct Carcinoma of the Kidney and Liver Metastasis

Suat Keskin

### **ABSTRACT**

We present clinical and radiological findings in a case of bellini duct carcinoma. This is a rare and aggressive kidney cancer originating from distal renal tubule. The patient underwent transperitoneal radical nephrectomy and the pathological report certified the diagnosis. Control computed tomography scan showed normal findings. But magnetic resonance imaging showed a heterogenous solid mass that is seen hypointense in T1 weighted imaging and hyperintensity in fat suppressed T2 weighted imaging in the liver. Microscopic examination revealed a deterioration structure, desmoplastic appearance and atypical cells with large hyperchromatic nucleus and evidence nucleolus. The histopathological diagnosis was a metastasis of bellini duct carcinoma.

**Key words:** Bellini duct carcinoma, radical nephrectomy, heterogenous solid mass, fat suppressed T2 weighted imaging, desmoplastic appearance

# Böbreğin Bellini Duktus Karsinomu ve Karaciğer Metastazı

### ÖZET

Bu vakada Bellini ductus karsinomunun (BDC) klinik ve radyolojik bulgularını sunmaktayız. Bellini duktus karsinomu distal renal tübülden köken alan agresif seyirli bir böbrek tümörüdür. Hastaya transperitoneal radikal nefrektomi uygulandı ve patolojik bugular tanıyı destekledi. Kontrol bilgisayarlı tomografide (BT) normal bulgular izlendi. Fakat manyetik rezonans incelemede (MRI) karaciğerde T1 ağırlıklı sekanslarda hipointens ve yağ baskılı T2 ağırlıklı sekanslarda hiperintens görünümde heterojen solid kitle izlendi. Mikroskopik incelemede detoryasyon gösteren yapılar, dezmoplastik görünüm ve hiperkromatik büyük nükleuslu ve nükleouslu atipik hücreler izlendi. Histopatolojik tanı BDC matastazını doğruladı.

**Anahtar kelimeler:** Bellini duktus karsinomu, radikal nefrektomi, heterojen solid kitle, yağ baskılanmış T2 ağırlıklı görüntüleme, dezmoplastik görünüm

## INTRODUCTION

Collecting or BDC is a very rare variant of kidney carcinoma, characterized by an aggressive course and an extremely poor prognosis (1). Unlike the more common variants of renal cell carcinoma that arise from the convoluted tubules of the renal cortex, this aggressive malignancy is derived from the renal medulla, possibly from the distal collecting ducts of Bellini. Another distinctive feature of collecting duct carcinoma is its propensity for showing infiltrative growth, which differs from the typical expansile pattern of growth exhibited by most renal malignancies, at pathologic examination (2). Collecting duct carcinomas demonstrate an aggres-

sive clinical course. Less than one-third of patients survive more than 2 years beyond diagnosis, and up to 40% have metastatic disease at presentation (3).

# **CASE**

A 41-year-old man was referred to our hospital in August 2009 for detailed examination of a right renal mass, which had been pointed out by a local physician who was treating the patient for abdominal pain, hematuria and renal stone. Laboratory examinations including urinary cytological examination revealed no abnormalities except for modest elevation of carcinoembryonic anti-

Ünye Government Hospital, Ordu, Turkey
Received: 02.11.2010. Accepted: 03.02.2011

Correspondence: Suat Keskin Ünye Government Hospital, Ordu, Turkey E-mail: drsuatkeskin@yahoo.com

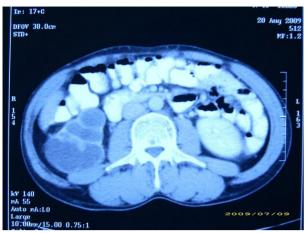

**Figure 1.** Lobulated cystic mass including septations and peripheral calcifications in CT in right kidney.

gen and C-reactive protein levels. Abdominal ultrasound showed a collecting tube enlargement in the upper pole of the right kidney. CT scan showed a lobulated cystic mass including septations and peripheral calcifications (Figure 1). This lobulated cystic mass spreaded to renal pelvis. The patient underwent transperitoneal radical nephrectomy on the right side through a lombotomic access with a preoperative diagnosis of renal tumor. Histopathologic examination revealed collecting duct carcinoma. The patient was called for control after one month. Control CT scan was performed and showed normal findings. But MRI showed a heterogenous solid

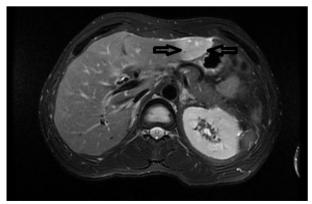

**Figure 2.** Heterogenous solid mass that is seen hyperintense in T2 weighted multiphase LAVA imaging in the left lobe of liver (arrows).

mass that is seen hypointense in T1 weighted imaging and hyperintense in T2 weighted multiphase LAVA (Liver Acquisition with Volume Acquisition) imaging in the liver (Figure 2). There was a heterogen pathologic enhacement in identified heterogenous solid mass. Liver biopsy was performed. It was carried out two biopsy materials (20 mm and 2 mm length) in tru-cut biopsy needle. Microscopic examination revealed a deterioration structure, desmoplastic appearance and atypical cells with large hyperchromatic nucleus and evidence nucleolus. The histopathological diagnosis was a metastasis of BDC. The patient was conducted to the other hospital for chemotherapy of liver metastasis.

### DISCUSSION

BDC which is a rare and aggressive primary renal neoplasm, arises precisely from the principal cells lining the distal collecting duct (Bellini duct) epithelium (4) and the distal renal tubules (5, 6). BDC is characterized by aggressive nature, frequent presence of local invasion or distal metastasis at the time of diagnosis and often fatal clinical course, though long lasting early stage was also reported (7). Over the past decade, fewer than 20 cases have been reported in the United States (1,8-10). A review of worldwide English literature identified a total of approximately 120 cases (1,8-16). The largest cohort consists of 81 confirmed BDC cases diagnosed at 66 Japanese Institutions. The overwhelming majority of reported BDC cases were metastatic at presentation and most exhibited extremely poor prognosis (16). Hematuria and lumbar or renal angle pain tend to be the most common presenting features (17). On CT, it normally presents as a solid lesion in the renal medulla with minimal contrast enhancement (18). In our patient, CT scan showed a lobulated cystic mass including septations and peripheral calcifications in right kidney and there wasn't a significant of liver paranchima on CT scan. But MRI revealed that a metastatic lesion in liver. In similarly most cases reported previously that the site of the metastasis was the liver (19,20). In contrast previously there were found liver metastasis in CT (1,21,22). In conclusion, BDC is a rare tumor with a clinically rapid and progressively malignant course. Its metastasis mustn't be only determined by CT scan. So in early stage MRI must be performed to find liver metastasis. Detailed, long-term follow-up to detect distant metastasis is, of course, also necessary.

# **REFERENCES**

- Milowsky MI, Rosmarin A, Tickoo SK, Papanicolau N, Nanus DM. Active chemotherapy for collecting duct carcinoma of the kidney: a case report and review of the leterature. Cancer 2002; 94: 111-6.
- Pickhardt PJ, Lonergan GJ, Davis CJ, Kashitani N, Wagner BJ. Infiltrative renal lesions: radiologic-pathologic correlation. RadioGraphics 2000; 20: 215-43.
- 3. Srigley JR, Eble JN. Collecting duct carcinoma of kidney. Semin Diagn Pathol 1998; 15: 54-67.
- Verdorfer I, Culig Z, Hobisch A, et al. Characterisation of a collecting duct carcinoma by cytogenetic analysis and comparative genomic hybridization. Int J Oncol 1998; 13(3): 461-4.
- Auguet T, Molina JC, Lorenzo A, et al. Synchronous renal cell carcinoma and Bellini duct carcinoma: a case report on a rare coincidence. World J Urol 2000; 18(6): 449-51.
- Dobronski P, Czaplicki M, Kozminska E, Pykalo R. Collecting (Bellini) duct carcinoma of the kidney - clinical, radiologic and immunohistochemical findings. Int Urol Nephrol 1999;31(5): 601-9.
- Kennedy SM, Merino MJ, Linehan WM. Collecting duct carcinoma of the kidney. Hum Pathol 1990; 21: 449.
- Chao D, Zisman A, Pantuck AJ, et al. Collecting duct renal cell carcinoma: clinical study of a rare tumor. J Urol 2002; 167: 71-4.
- Gollob JA, Upton MP, DeWolf WC, Atkins MB. Long-term remission in a patient with metastatic collecting duct carcinoma treated with taxol/carboplatin and surgery. Urology 2001; 58: 1058.
- Vecchione A, Galetti TP, Gardiman M, et al. Collecting duct carcinoma of the kidney: an immunohistochemical study of 11 cases. BMC Urol 2004; 4: 11.
- 11. Peyromaure M, ThiounnN, Scotte F, Vieillefond A, Debre B, Oudard S. Collecting duct carcinoma of the kidney: aclinicopathological study of 9 cases. J Urol 2003;170: 1138-40.

- Kirkali Z, Celebi I, Akan G, Yorukoglu K. Bellini duct (collecting duct) carcinoma of the kidney. Urology 1996; 47: 921-3.
- 13. Antonelli A, Portesi E, Cozzoli A, et al. The collecting duct carcinoma of the kidney: a cytogenetical study. Eur Urol 2003; 43: 680-5.
- 14. Mejean A, Roupret M, Larousserie F, Hopirtean V, Thiounn N, Dufour B. Is there a place for radical nephrectomyin the presence of metastatic collecting duct (Bellini) carcinoma? J Urol 2003;169:1287-90.
- 15. Matz LR, Latham BI, Fabian VA, Vivian JB. Collecting duct carcinoma of the kidney: a report of three cases and review of the literature. Pathology 1997; 29: 354-9.
- Tokuda N, Naito S, Matsuzaki O, Nagashima Y, Ozono S, Igarashi T. Collecting duct (Bellini duct) renal cell carcinoma: a nationwide survey in Japan. J Urol 2006; 176: 40-3.
- De Diego RE, Pascual SC, Gutierrez BJL, et al. Bellini's carcinoma. Our experience. Arch Esp Urol 2000; 53(7): 611-6.
- Fukuya T, Honda H, Goto K, et al: Computed tomographic findings of Bellini duct carcinoma of the kidney. J Comput Assist Tomogr 1996; 20: 399-403.
- Dimopoulos MA, Logothetis CJ, Markowitz A, Sella A, Amato R, Ro J. Collecting duct carcinoma of the kidney. Br J Urol 1993; 71: 388-91.
- Nomura M, Nagaoka A, Ueno Y, et al. Bellini duct carcinoma: a case report. Nishinihon Hinyokika 1994; 56: 1078-81.
- 21. Staehler M, Schöppler G, Haseke N, et al. Carcinoma of the collecting ducts of Bellini of the kidney: adjuvant chemotherapy followed by multikinase inhibition with sunitinib. Clin Genitourin Cancer 2009; 7(1): 58-61.
- Natsume O, Ozono S, Futami T, Ohta M. Bellini Duct Carcinoma: a Case Report. Jpn J Clin Oncol 1997;27(2)107-110.
- 23. Argani P, Rosai J. Thymoma arising with a thymolipoma. Histopathology 1998;32: 5568-78.