ATYPICAL FIBROXANTHOMA OF THE EYELID

Adil Kılıç¹, Mustafa Kösem², Adnan Çınal¹, Tekin Yaşar¹, Ahmet Demirok¹

Yüzüncü Yıl University, Faculty of Medicine, Departments of Ophthalmology¹ and Pathology², Van, Turkey

Atypical fibroxanthoma (AFX) is probably a neoplasm of fibrohistiocytic lineage. The tumor arise in the skin and has strikingly atypical properties. We report a case of AFX that was excised from the left lower eyelid of a twelve-year-old girl. The nodular mass was reported as AFX. Though this tumor has the capability to recur aggresively, no recurrence was noted in the present case. Malignant fibrous histiocytoma, atypical fibrous histiocytoma, squamous cell carcinoma, sarcoma, dermatofibroma protuberans, and reticulohistiocytoma should be included in differential diagnosis.

Key words: Atypical fibroxanthoma, eyelid,

Eur J Gen Med 2008; 5(1):45-47

INTRODUCTION

Atypical fibroxanthoma (AFX) is an uncommon, fibrohistiocytic tumor of the skin that occurs due to actinic damage in the elderly (1). AFX rarely affects eyelid (2). It appears as solitary nodule that smaller than 2 cm (3). Boynton was the first to describe a case of AFX involving the eyelid in the literature (2). Aggresive recurrence was reported in few AFX cases, despite the benign nature of the tumor (4). Surgical excision with tumor-free borders is curative (1).

Malignant fibrous histiocytoma, atypical fibrous histiocytoma, squamous cell carcinoma, sarcoma, dermatofibroma protuberans, and reticulohistiocytoma should be included in differential diagnosis (1,5,6).

As far as we are aware, the present case of AFX is the third one involving the eyelid in the ophthalmic literature (1,2).

CASE

A twelve-year-old girl presented with a nodular mass involving the left lower eyelid. The mass increased in size over several months. The slit-lamp examination of the left eye revealed an encapsulated pinkish-white, elastic, exophitic mass that was measured $10 \times 8 \times 5$ mm. An

excisional biopsy was performed at our eye clinic.

On examination the visual acuity was 20/20 in either eye. Both the slit-lamp examination of the right eye, and the fundus examination of either eye revealed normal findings. No proptozis was observed. Excursions were full. The remainder of her ophthalmological examination was not remarkable. No recurrence was noted five months after excision. The pathologic findings were consistent with AFX. Macroscopically, the tumor mass was encapsulated with its off-white and solid cut surface.

Microscopically, the tumor tissue was characterized by bizarre cells arranged in a haphazard pattern. The tumor was covered by squamous epithelium. There were dilated capillaries and lymphatics adjacent to the tumor (Figure 1). No necrosis was noted. The tumor cells were round-shaped and exhibited multinucleation, pleomorphism numerous mitotic figures. Inflammatory cells intermingling with the tumor cells detected. Immunohistochemic were ally, the tumor cells showed strong and diffuse positivity with vimentin (Figure 2), widespread positivity with CD68, and diffuse, but weak positivity with CD99.

Correspondence: Dr. Adil Kılıç

YYÜTF Araştırma Hastanesi Göz Hastalıkları AD Van,

Turkey

Tel: 905332036031, Fax: 904322166563

 $E\text{-}mail:\ kilicadil@gmail.com$

Kılıç et al.

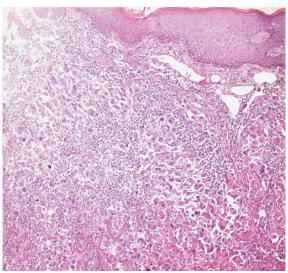

Figure 1. Atypical fibroxanthoma abutting on epidermis. Dilated vessels are seen adjacent to the tumor (H-E X 100)

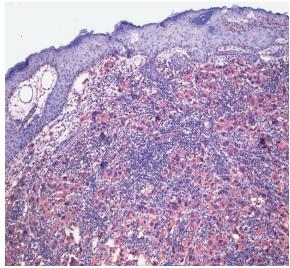

Figure 2. Diffuse positivity of the tumor cells with vimentin (Immunoperoxidase X 100)

DISCUSSION

In 1973, AFX of the skin was recognized as a tumor that behaves in a benign fashion, despite its atypical appearance (7,8). Later on, its metastatic potential was described in 1986 (8). Associations with metastases and poor prognosis include recurrence, previous radiation, invasion, vascular invasion, and tumor necrosis (2). AFX has male dominancy (9). AFX is a member of the family of spindlecell and pleomorphic neoplasms of skin (6). AFX is reactive for cathepsin-B, alpha-1antichimotrypsin, and alpha-1-antitrypsin (6). Furthermore, AFX stains positively for vimentin, and negatively for S100 and epithelial membrane antigen (1). AFX was also reported to be positive for CD68 and CD99 (10,11). The tumor cells in our case showed strong and diffuse positivity with vimentin, widespread positivity with CD68, and diffuse, but weak positivity with CD99. AFX has substantial morphologic and immunohistochemical similarities to malignant fibrous histiocytoma (MFH) (6). MFH stains positively for vimentin (12). MFH occurs in deep soft tissues and requires complete excision with wide margins. On the contrary, AFX originates in the dermis and localized excision is adequate for the treatment (1). AFX is superficially located with epidermal ulceration or atrophy of the overlying skin (1). AFX has a predilection for head and neck, whereas MFH commonly involves

lower and upper exremities (13). It is also difficult to differentiate the neoplasm from squamous cell carcinoma (SCC) (1). SCC stains positively for cytokeratin and epithelial membrane antigen, but does not stain for vimentin and S100 (1).

Solar radiation is a definite risk factor for AFX, whereas irradiation is a probable risk factor for the tumor (3). Our case denied any irradiation. Despite the 7-12% recurrence rate reported in the literature, our case did not recur five months after excision (3).

To conclude, diagnosing AFX of great importance for the ophthalmologists, since the tumor can either invade the orbit locally or probably metastatise, and earlier localized excision of the tumor by histologic examination of its surgical borders, solely, controls the the disease.

REFERENCES

- Rice CD, Gross DJ, Dinehart SM, Brown HH. Atypical fibroxanthoma of the eyelid and cheek. Arch Ophthalmol 1991;109:922-3
- 2. Bonyton JR, Markowitch Jr W, Searl SS. Atypical fibroxanthoma of the eyelids. Ophthalmology 1989;96:1480-4
- Huether MJ, Zitelli JA, Brodland DG. Mohs' micrographic surgery fort he treatment of spindle cell tumors of the skin. J Am Acad Dermatol 2001;44:656-9
- Starink TM, Hausman R, Van Delden L, Neering H. Atypical fibroxanthoma of the skin. Br J Dermatol 1977;97:167-77

- Poleksic S, Kalwaic J H, Bialas RF. Benign atypical fibroxanthoma or a malignant tumor? A warning. Plast Reconstr Surg 1976;58:501-5
- 6. Silvis NG, Swanson PE, Manivel JC, Kaye VN, Wick MR. Spindle-cell and pleomorphic neoplasms of the skin. A clinicopathologic and immunohistochemical study of 30 cases, with emphasis on atypical fibroxanthomas. Am J Dermatopathol 1988;10:9-19
- 7. Fretzin DF and Helwiq EB. Atypical fibroxanthoma of the skin. A clinicopathologic study of 140 cases. Cancer 1973;31:1541-52
- 8. Helwig EB, May D. Atypical fibroxanthoma of the skin with metastasis. Cancer 1986;57: 368-76
- Leong AS and Milios J. Atypical fibroxanthoma of the skin: a clinicopathological and immunohistochemical study and a discussion of its histogenesis. Histopathology 1987;11: 463-75

- 10. Murali R, Palfreeman S. Clear cell atypical fibroxanthoma-report of a case with review of the literature. J Cutan Pathol 2006;33:343-8
- Monteagudo C, Calduch L, Navarro S, et al. CD99 immunoreactivity in atypical fibroxanthoma: a common feature of diagnostic value. Am J Clin Pathol 2002;117: 126-31
- 12. Boehlke CS, FrueH BR, Flint A, Elner VM. Malignant fibrous histiocytoma of the lateral conjunctiva and anterior orbit. Ophthal Plast Reconstr Surg 2007;23:338-40
- Nagano H, Deguchi K, Kurono Y. Malignant fibrous histiocytoma of the bucca: A case report. Auris Nasus Larynx 2007; 19 PMID: 17888601 [Epub ahead of print]